

IJMPR 2019, 3(3), 46-54

International Journal of Modern Pharmaceutical Research

www.ijmpronline.com

STEP BY STEP RADICAL CHOLECYSTECTOMY IN EARLY GALLBLADDER CANCER- AN ANALYSIS

Dr. Abhijit Sarma and Dr. Purujit Choudhury*

Associate Professor of Surgery Gauhati Medical College.

Received on: 20/04/2019	ABSTRACT					
Revised on: 10/05/2019	GBC is an "Indian disease" and Indian surgeons have to be prepared to accept the					
Accepted on: 30//05/2019	"challenge" of GBC. Gallbladder cancer (GBC) is common in Northern India. And					
	probably highest in the world. The western world has a pessimistic attitude towards					
	GBC resulting in inadequate management of even early GBC. At the other extreme is					
*Corresponding Author	the Japanese aggressiveness with high mortality but very few actual long-term					
Dr. Purujit Choudhury	survivors. The Indian surgeons have adopted a Buddhist "middle path" — aggressive					
Associate Professor of	surgical approach for "less advanced" GBC and non-surgical palliative approach for "more advanced" CBC. As we know callbladder cancer (CBC) is the fifth most					
Surgery Gauhati Medical	"more advanced" GBC. As we know gallbladder cancer (GBC) is the fifth most common cancer of the gastrointestinal tract and the most common cancer of the biliary					
College.	tract worldwide. T1, T2 (early GBC) and some T3 are treated with extended					
Concge.	cholecystectomy (en-bloc resection of liver and lymph node dissection of the					
	hepatoduodenal ligament) with or without resection of the common bile duct. There is					
	a different of opinion regarding the extent of liver resection for GBC among the					
	surgeons that ranges from non anatomical wedge resection of the gallbladder bed or an					
	anatomical liver resection of segment IVb and V, to an extended hepatectomy for					
	advanced GBC. However, what constitutes an optimal extent of liver resection for the					
	early operable GBC remains a matter of contention and largely depends on the surgeon's preference with no strong evidence available supporting the superiority of					
	one technique over another. The results in terms of disease outcome and survival are					
	comparable and hence need a meticulous study to achieve standardization. This review					
	summarizes in brief the present literature on the subject. Staging laparoscopy to detect					
	metastatic deposits on liver, peritoneum and omentum, and upper gastrointestinal					
	endoscopy (UGIE) to detect duodenal infiltration which indicates unresectability and					
	majority do not perform pancreaticoduodenectomy for GBC. The favored procedure is					
	extended cholecystectomy (EC) which includes a 2-3 cm non-anatomical wedge of					
	liver in the GB bed and the lymph nodes in hepatoduodenal ligament, behind the					
	duodenum and head of pancreas and along the hepatic artery to the right of celiac axis.					
	EC can achieve R0 resection in patients with T1-T2 and T3 disease.					
	KEYWORDS: Gallbladder cancer (GBC); non anatomical wedge resection; segmental IVb and V liver resection; survival; recurrence, cholelithiasis, RCT (radio-chemo therapy).					

INTRODUCTION

Gallbladder cancer — an "Indian disease"

Gallbladder cancer (GBC) is the most common biliary tract malignancy worldwide — more common than cholangiocarcinoma, which somehow has received more attention than GBC from surgeons.; GBC constitutes 80 85% of the total biliary tract cancer.^[11] Incidence rates of GBC are low (around 1 per 100 000 per year) in the west (United States, United Kingdom, Australia, and New Zealand). Areas of high incidence rates are in Central and South America, Central and eastern Europe, and Japan. It is a lethal and deadliest disease with a dismal prognosis and mean overall survival and 5% respectively.^[2]

Recently, the Indian Council of Medical Research1 has reported that incidence rates for GBC in women in Northern India — more than 9 per 100 000 per year — are one of the highest in the world. GBC is the most common malignancy of the gastrointestinal tract in women1 and the most common cause of malignant surgical obstructive jaundice in Northern India.^[2] Several northern Indian centers had reported many experiences with GBC in the 1970s and 1980s.^[3] The All India Institute of Medical Sciences (AIIMS), New Delhi group has highlighted the dismal prognosis in patients with GBC. The incidence of incidentally detected GBC varies from 0.23%.^[3] GBC incidence is extremely variable by geographical region and racial ethnic groups. The highest

incidence of GBC occurs in Chileans and Bolivians, with Chile recording the highest prevalence (16 27/100,000) and the highest mortality of 5.2% for GBC cases in the world.^[4] The high risk areas in Asia include India (14 21.5/100,000), Pakistan (11/100,000) and Japan (7/100.000).^[5] GBC is a common cancer in northern and northeastern states of India. High prevalence of the disease is seen in Uttar Pradesh, Bihar, Orissa, West Bengal and Assam. GBC ranks amongst the first 10 cancers in the ICMR registries (2006 2008) of Delhi, Dibrugarh, Kolkata, Bhopal and Mumbai and its incidence in North India seems to be rising.^[6] Surgery (R0 resection) is the main stay of treatment of this disease as because GBC is relatively resistant to currently known chemotherapy and radiotherapy regimens (CRT). The prime purpose of this article is to highlight the controversial issues regarding the extent of liver resection in early GBC (namely T1, T2) and some T3 disease (AJCC recent 8th edition) with minimal liver infiltration so as to achieve an adequate oncological clearance and pursue oncologic principle.

Surgical Anatomy

The gallbladder is a pear shaped structure with a volume of 30-60 ml that acts as an extra hepatic reservoir for bile. Its different parts include the fundus, body, infundibulum with the Hartmann's pouch(pathological) and neck. The attachment of gallbladder to the inferior surface of liver, known as the gallbladder fossa marks the separation of the left and right lobes of the liver (functional). The gallbladder is located underneath the inferior surface of liver near inferior border, enveloped by the segment IVb and V.The Glisson's capsule is absent in the region of attachment of the gallbladder to the liver and this common surface provides the venous and lymphatic drainage of the gallbladder. The venous drainage of gallbladder is through multiple veins which enter the liver through the gallbladder fossa (segment IVb and V) and join tributaries of the hepatic veins. The rest of the gallbladder is drained by one or two cystic veins which commonly enter the liver, either directly or after joining the veins draining the hepatic ducts and the upper part of the bile duct.^[6] There are 2-20 cholecystic veins that drain directly in the middle hepatic vein radicals forming the basis of enbloc hepatic resection T1b and above GBC. There is rarely a venous communication to portal vein. In early mucosal lesion (T1a) venous invasion is very rare. The wall of the gallbladder is characteristically different from rest of the gastrointestinal tract as it does not contain submucosa and muscularis mucosa. The wall comprises of mucosa (epithelium and lamina propria), muscularies layer (3 underdeveloped layers), perimuscular connective tissue and serosa on the peritoneal surface. This anatomical fact that serosa is not present towards the hepatic side is reflected in the early hepatic invasion seen in GBC.^[7] Liver invasion in GBC can be of four types:

- 1) Liver bed type: Direct invasion across gallbladder bed.
- 2) Hepatic hilum type: direct invasion along the Glissonian sheath of ducts.
- 3) Metastasis to the gallbladder bed segments of the liver i.e. segment IVB and V.
- 4) Generalised liver metastasis.^[8,9]

The liver bed type and sebment IVB and V invasion are amenable to gallbladder bed wedge resection or a formal anatomical resection of segments IV B and V, however the Hilum type of liver invasion usually mandates an extended liver resection with a possible vascular resection and reconstruction.

Tis	In situ			
T1a	Lamina propria			
T1b	Muscular invasion			
T2	Perimuscular connective tissue			
T2a	Towards serosa but not involved			
T2b	Towards liver but not involved.(Here serosa is absent.			
T3	Serosal invasion and/or direct liver invasion and/or single extra hepatic organ			
T4	Tumor invade portal vein/hepatic artery and/or 2 or more extra hepatic organ			
N1	1-3 regional lymph nodes involved.			
N2	4 or more regional lymph nodes involved.			
M1	Distal metastases			

Table 1: TNM Staging (as per	AJCC 8 th Edition). ^[10,11]
------------------------------	---

Stage1a	Stage 1b	Stage 2a	Stage 2b	Stage 3a	Stage 3b	Stage 4a	Stage 4b
T1a	T1b	T2a	T2b	T3a	T1-3N1M0	T4N0-	Any TN 2M0/
N0M0	N0M0	N0M0	N0M0	N0M0	11-3111110	1M0	AnyTN0M1

Extent of liver resection

Recent surgical literature has documented an increase of 5 year survival rates from 5-12% up to 38%.^[12] Because the survival of patients treated by palliative chemotherapy or radiation is poor, limited to months, an

aggressive surgical approach to the locally confined disease is justified. The basic principal of determining the extent of resection is to achieve a microscopic negative surgical margin (R0 resection), while preserving the maximal amount of liver parenchyma. The algorithm of surgical procedures mainly comprises of a cholecystectomy, liver resection, with or without common bile duct resection, regional lymph node dissection in an en bloc fashion and an occasional adjacent organ resection to achieve a R0 resection. There is considerable controversy regarding what exactly constitutes an "aggressive surgical approach".^[13] With respect to the liver resection in early gallbladder cancer lesions, the surgical options include a non anatomical wedge resection of ≥ 2 cm of adjacent normal liver tissue of the gallbladder bed or an anatomical parenchyma sparing segment IVb + V resection of liver.

Wedge Resection of the Liver

The advantage of a non anatomic wedge resection is that it requires little dissection at the liver hilum which makes the surgical procedure less tedious. However it has certain disadvantage too like increased bleeding and increased risk of injury to the right portal vein and the right hepatic duct owing to its non anatomical nature of resection.^[8] The main modes of hepatic spread from resectable gallbladder cancer involve both direct invasion and portal tract invasion (lesions within the portal tracts of adjacent liver), the latter of which features intrahepatic lymphatic Invasion.^[14,15]

Wakai et al in 2010 documented that the portal tract invasion is seen only in the vicinity (within about 1 cm) of the advancing margin of direct liver invasion.^[14] Shirai et al in 2012 demonstrated that a hepatectomy margin of approximately 2 cm or more in radical cholecystectomy gives a sufficient oncological clearance. There was no local recurrence in hepatectomy margins reported in their study including 145 patients, 52 of whom underwent wedge resection taking approximately 2 cm or more hepatectomy margin during extended cholecystectomy, which supports the validity of a wedge resection. They suggested that while performing a wedge hepatectomy for invasive tumor, the entire cystic plate should be resected because incomplete excision of the cystic plate violates the suberosal plane of the gallbladder and thus may leave behind tumor cells in this plane. Also, complete excision of the cystic plate facilitates removal of the adipose tissue within the triangle of Calot, which usually contains cystic duct node(s).^[16] In order to address the issue of efficacy of gallbladder bed resection vs. segment 4b+5 resection, Horiguchi et al in 2013 compared these two methods using nation wide data from the Japanese Biliary Tract Cancer Registry and a questionnaire survey.^[17] They analyzed the data of 85 patients with pT2N0 GBC with a median follow up of 85 months. Fifty Five patients were treated with gallbladder bed resection while 30 patients were subjected to segment 4b + 5 resection. They found no difference in 5 year survival rate (76.2% for gallbladder bed resection vs. 65.9% for segment 4a + 5, p = 0.53) and disease free survival rate (74.4% for gallbladder bed resection vs. 63.3% for segment 4z+5,p=0.23). They concluded that there was no difference in incidence of recurrence in two groups

(32.7% for gallbladder bed resection vs. 26.7% for segment 4b+5, p=0.39); moreover, the pattern of hepatic recurrences in two groups was also not different statistically.

Araida et al conducted a questionnaire based retrospective study of 4243 cases of GBC operated at 112 institutions belonging to Japanese society of Biliary Surgery.^[18] There were 293 patients with pT2 lesion and 192 patients with pT3 GBC who had undergone a Ro resection and had no hepatoduodenal ligament invasion. Among pT2 patients, there was no statistically significant difference in 5 year cumulative survival whether patients had undergone gallbladder bed resection of segment 4b+5 resection and irrespective of tumor being on hepatic side (72% for segment 4a+5,p =0.77) or on peritoneal side (86% for gallbladder bed resection vs. 78% for segment 4a+5, p = 0.98). There was no difference in frequency of liver metastasis in two groups (7.8% for gallbladder bed resection vs. 3.3% for segment 4a+5, p = 0.90; there was no predilection for segment 4a+5 liver metastasis in gallbladder bed resection group. Among pT3 lesions, there was no statistically significant difference in 5 year cumulative survival whether patients had undergone gallbladder bed resection or segment 4b+5 resection or right hepatectomy irrespective or hepatic invasion being absent (51% for gallbladder bed resection vs. 38% for sebment 4a+5 vs. 46% for right hepatectomy, p = 0.98) or present (32% for gallbladder bed resection vs. 29% for segment 4a+5 vs. 30% for right hepatectomy, p value 0.38); again, the rates of liver metastasis in these three groups were not different.

In an unpublished study comprising of thirty consecutive gallbladder cases, including both primary as well as incidental gallbladder cancer patients, resection of $a \ge 2$ cm wedge of apparently normal liver tissue was undertaken during extended cholecystectomy. The identification of normal liver tissue was based on assessment with preoperative radiological imaging, to see extent of liver infiltration on CECT. Intra operatively both palpation and intra operative ultrasound was used to obtain a negative margin status. There were 12 patients each of T2 and T3 stage, 5 patients of T1 stage and 1 patient of stage T4, on final pathological examination. In the study, a negative liver margin was obtained on resection of liver. The liver resection margin clearance obtained in the study was 8mm (minimum) to 20 mm (maximum), on pathological assessment.

Anatomical/segmental resection of liver

Yamaguchi et al, have shown that anatomically the distance from the neck of the gallbladder to the right hepatic duct is only 2 mm and the distance to the bifurcation of the right anterior and posterior duct is 6mm.^[12] Based on this finding they suggested that surgical strategy for GBC should rely not only on the depth of invasion but also upon the site of gallbladder

tumor, thus propagating against a non anatomical resection for gallbladder neck cancer lesions.

Sugita et al in 2000 demonstrated that the venous drainage of gallbladder occurs through multiple cystic veins which drain into segment IV B and V of liver.^[6] Yoshimitsu et al in their study supported this by demonstrating cholecystic venous drainage through helical computed tomography by injecting contrast medium in the cholecystic artery.^[19] For the proponents of anatomical segment IVB and V liver resection, this anatomical knowledge forms the basis of theoretical superiority of segment IVB+V or extended liver resections over wedge liver resection as a part of extended cholecystectomy to prevent micro metastasis.

The philosophy of micro metastasis to segment IVb + V could not gain support among surgeons in the light of contrasting available literature and that is when disease recurs in GBC following treatment, it involves both lobes of liver and does not have predilection for segments IVb + V.^[17]

Ogura et al in 1998 measured the distance between the front of the carcinoma invasion and the resection plane in the hepatic parenchyma.^[8] The distance ranged between 12-20 mm after wedge resection, 16-35 mm after resections of segments IVB + V and 28-58 mm after extended hepatic resections. They suggested that wedge resection of the liver bed and resection of segments IVb + V are advisable for carcinoma localized to the gallbladder alone and for liver bed type with minimal hepatic invasion and an extensive tumor growth pattern. Extensive hepatic resection should be done for GBC of the invasive liver bed and hepatic hilar type. Pawlik et al suggested that margin status was associated with survival, not extent of anatomical or nonanatomical hepatectomy.^[19] Many studies addressed this issue and postulated that wedge resection of gallbladder bed is sufficient for addressing the liver invasion as long as R0 resection can be achieved.^[15,16,17]

In a study conducted by Angelica et al in 2009 at MSKCC, a total of 109 patients underwent evaluation and surgical treatment for adenocarcinoma of the gallbladder.^[21] Overall, 36 patients (35%) underwent major hepatectomy, while the remaining were subjected to segment IVB + V liver resection. Of these 36 patients, 21 had vascular inflow involvement mandating major hepatic resection and 15 patients without vascular involvement underwent empirical major hepatectomy. Presence of vascular inflow involvement or performance of a major hepatectomy was not associated with a change in disease specific survival (DSS). Patients who underwent major hepatectomy had median survival of 27 months and predicted 5 years survival of 31% compared with 45 months and 43% for patients who did not undergo major hepatic resection (p = 0.10). Postoperative mortality occurred in 5 of 109 patients (5%), and all of these deaths were in patients who had undergone major

hepatectomy and bile duct excision (p=0.006). They concluded that tumor biology and stage, rather than extent of resection, predicts outcome after resection for GBC. Major hepatic resections, including major hepatectomy and CBD resection should be done to achieve R0 resection when required and is not mandatory.

PATIENTS AND METHODS

Total ninety five patients of early GBC were operated at Gauhati Medical College by our team from January, 2015 till January, 2019. All the patients were subjected for radical (extended cholecystectomy). All the patients were considered as early GBC but above Tis and T1a lesion (as per AJCC-8th edition).Because Tis and T1a lesions are only managed by simple cholecystectomy with no adjuvant chemo-radio therapy (as per guideline). Female male ration is 3:1 with 63 female and 32 male .29% of patients(28 patients) are belongs to incidental group. Out of twenty eight patients female were twenty five and four are male. Ten patients had obstructive type of jaundice out of which 7 were female. Two patients are found to be under T1a and no further treatments were adopted except simple cholecystectomy. They were advised for follow up.90% of total patients were from rural area and of poor socio-economic back ground. None of the patients gave +ve family history. All the patients were thoroughly investigated by CT scan and all routine investigations. MRCP advised for only jaundice patients and CA19-9 found to be high in seventy eight patients and rest were within normal limit.MRI in some patients were advised to get T stage.Histopatholy of gallbladder confirmed adenocarcinoma and T stage of the disease. Tissue biopsy in pre-operative stage was not advocated. Total seven patients showed cystic duct cut margin positive.One patient had peritoneal metastases detected in the preincision laparoscopy and was excluded from radical surgery. One patient had interaortocaval (station (16b1) +ve for malignancy per-operatively by Frozen section and deferred from further radical approach.All other group of lymph nodes were found to be reactive. The patients were subjected for radical cholecystectomy when 10-15 lymph nodes were harvested in different cases. All lymph nodes were assessed by frozen technology. Cystic duct positive patients were subjected total excision for CBD with Roux en Y hepaticojejunostomy.Adjuvant chemotherapy was applied in every patient who were T1b and above lesion. Patients were followed up in every 6 months interval.

Steps of Radical Surgery

- 1. Patients preparation.Figure.1
- 2. Incision. Preferably bilateral subcostal and Makuchi.Figure.2
- 3. Pre-Incision diagnostic laparoscopic.
- 4. Interaortocaval Dissection and 16b1 send for Frozen.
- 5. Station13 dissection.

Choudhury et al.

- 6. Hepatoduodenal dissection and all lymphatics and fibrofatty tissue removed. Station 12 send for Frozen. Figure. 3Cystic duct cut margin send for Frozen in both incidentalFigure.6,7 and non incidental gallbladder cancer
- 7. Wedge resection of liver.Figure.4,5
- 8. Mono, bipolar and harmonic used for dissection.

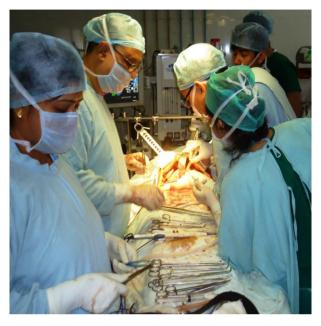

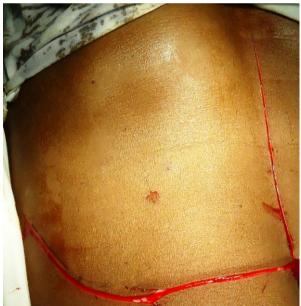

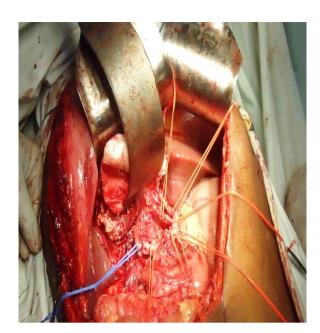

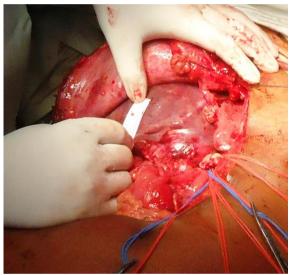

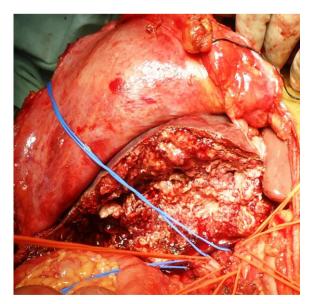

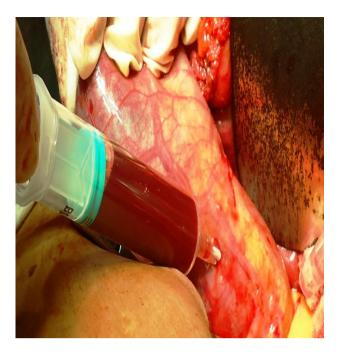

DISCUSSION

Early diagnosis and aggressive surgical resection provide the only chance for a cure for GBC.^[22] However, the extent of parenchymal resection should be dictated by the T-stage of GBC and the ability to obtain a R0 resection. The sole idea of liver resection lies with the principal of achieving a negative surgical margin, while preserving the maximal amount of liver parenchyma.

For patients with Tis and T1a (Table-1) tumors, a simple cholecystectomy with negative margins is sufficient. Patients with T1 a disease who undergo simple cholecystectomy alone can be expected to have a disease free survival between 90 and 100%. By contrast, the management of T1b GBC is more controversial.^[23] For T1b lesions, a simple cholecystectomy may be sufficient as long as negative margins are achieved.^[23] Tata group (Mumbai) reported that Tis and T1a are the tumor which do not intended for radical surgery and only cholecystectomy is suffice. They reports that T4 lesions are unresectable. Hari et al also reported an improved 5 year survival of 50% to 79% in patients undergoing extended cholecystectomy for T1b lesions. While these findings may reflect stage migration with more adequate surgical staging, nonetheless, it is important to note that 15% of patients withT1b disease had lymph node metastasis,^[25] and chances for recurrence have been reported as high as 60% in those treated with simple cholecystectomy.^[26] Most of the Japanese surgeons are skeptical to undertake segmental resection over wedge resection as part of radical operation. They have documented through their studies that for T2 and T3 GBC there is no difference in 5 year survival rate, disease free survival rate and incidence of recurrence in two groups. Interestingly, there was an improved outcome in terms of 5 year survival rate and disease free survival rate with gallbladder bed wedge resection although statistically non significant (p>0.05).^[16,17] Tata group reports that no survival benefit on hepatectomy over wedge resection. They did not find any evidence in favour of segment IVb + V resection over gallbladder bed resection when liver was not directly infiltrated. Araida et al,^[17] found that this finding was irrespective of the tumor being on hepatic side or on peritoneal side. They also observed the patients in the gallbladder bed resection group did not show any predilection for segment IVb + V liver metastasis.

Another important issue to test the validity of any surgical oncological procedure is the margin status. It is one of the most important predictive measures of long term outcome for any resectable cancer. In this regard, the study by Ogura et al.^[8] needs a special mention for they recommended extensive hepatic resection for GBC infiltrating the liver and hepatic hilar type GBC. However, Shirai et al in 2012 demonstrated that with a \geq 2 cm hepatectomy margin taken during wedge resection a sufficient oncological clearance can be achieved,^[15] Pawlik et al also suggested that margin status was associated with survival, not the extent of anatomical or non-anatomical hepatectomy.^[19] Angelica et al demonstrated that significant independent predictors of survival were overall T and N stage (Table-2) and histologic differentiation that is tumor biology and stage, rather than tumor location or extent of hepatectomy in GBC.^[20]

148 patients studied-

No difference between major hepatectomy VS Wedge resection.

► T M Pawlik et al J Gasterol Surg 2007.

GBC without hepatoduodenal ligament invasion and without loco regional involvement wedge resection of GB (2-3 cm) preferable to hepatectomy.

► A Cavellaro et al. International J. Surg, 2014.

In general- Tis+T1a= 5 year survival after simple cholecystectomy is 99-100%.Lymph node metastases is 0-2.5% but no adjuvant recommended.In T1b+T2=5 year survival after simple cholecystectomy is 40-50% but it become 80% if radical done;In T3 lesion=5 year survival after simple cholecystectomy is 0-15% but it is 25-65% after radical.

 Table 2: Incidence of LN Mets in different T stages

 (Cavallaro A et al, 2012).

T Stage	Lymph nodes involvement (%)
Tis+T1a	0-25
T1b	15-25
T2	30-50
T3	45-75
T4	85

Prevention

Realizing that cure may not be an achievable goal, especially in patients with advanced GBC, several Indian groups are concentrating on the aetiopathogenesis and

primary prevention of GBC. The Varanasi group has evaluated the role of bacteria in bile,67 erythrocyte membrane fatty acids,^[22] chronic typhoid carriage,^[23-25] diet,^[29,30] metals,^[26,27] heavy metals,^[26,27] pesticides,^[28] diet,^[29,30] micronutrients,^[31] hormonal factors,^[32] cytochrome P-450 expression,^[33] and trace elements,^[34] in the causation of GBC. Indian groups have also been studying alterations in bile composition in patients with GBC.^[1] ^{41]} The AIIMS group has also investigated the role of the typhoid-carrier state in the causation of GBC.^[42] The King George's Medical University, Lucknow group has evaluated the expression of p53 in GBC,^[43] and the GB Pant Hospital group has looked into the association between anomalous pancreatico-biliary ductal union and GBC.^[44] The SGPGIMS group has investigated the role of the *K*-ras oncogene, ^[45] and the apolipoprotein B-100 Xbal gene,^[46] in GBC. The SGPGIMS group joined hands with the University of Tsukuba, Japan, to investigate the role of cyclo-oxygenase expression,^[47] and MUC 1 core protein in GBC.^[48] Gallstone disease (GSD), the most important risk factor for GBC, is also common in Northern India.^[49] Secondary prevention by cholecystectomy prophylactic in persons with asymptomatic gallstone disease(GSD), however, is controversial, as there is no evidence to support it.^[50,51] The SGPGIMS group has standardized methods of quantification of bile acids,^[52] and cholesterol,^[53] in bile, using nuclear magnetic resonance (NMR) spectroscopy, and the group is currently studying stones obtained from patients with GBC to see if these stones differ in their chemical composition from those obtained from patients with GSD. It is apparent to see differences in CT density between stones from patients with GBC and those from patients with GSD (SGPGIMS unpublished data 2007). These differences, if any, may be used to select out persons with asymptomatic GSD who may be at a higher risk to develop GBC and may, therefore, be advised to undergo pre-emptive cholecystectomy. Role of prophylactic cholecystectomy in certain benign condition other than gallbladder pathology which may precipitate gallbladder cancer in course of time has also been seriously considered.

CONCLUSIONS

Wedge resection of gall bladder bed with ≥ 2 cm apparently normal liver margin provides an adequate oncological clearance for stage T1b, T2 and some T3 tumors with limited hepatic invasion. In this scenario, the disease free survival, 5 year survival and recurrence rates are comparable to anatomical or segmental resection of liver. Segment IVb and V resection or an extended hepatectomy with or without portal vein resection may be required for extensive hepatic hilar or vascular invasion. The extent of hepatectomy should be tailored to the degree of liver invasion so as to achieve a R0 resection while preserving the maximal liver parenchyma.Biology of tumor dictates prognosis.

REFERENCES

- 1. Piehler JM et al. Primary carcinoma of the gallbladder. Surg Gynecol Obstet, 1978; 147: 929-942.
- 2. Shaffer EA et al. Gallbladder cancer: epidemiology and outcome. Clinico-Epidemiology, 2014; 6: 99-109.
- 3. Fuks D, Regimbeau JM, Le Treut YP, et al Incidental gallbladder cancer by the AFC-GBC, 2011; 35(8): 1887-97.
- 4. Rios-Dalenz JL et al. Risk factors for gallbladder cancer. An international collaborative case control study. Cancer, 1995; 76: 1747-1756.
- 5. National Cancer Registry Programme. Three year report of the Population Based Cancer Registries 2006-2008. New: Indian Council of Medical Research, 2010.
- 6. Statake M et al. Intrahepatic gallbladder: analysis by angio CT. Surgery, 2000; 128(3): 417 421.
- 7. Wernberg JA, Lucarelli DD. Gallbladder Cancer. Surg Clin North Am, 2014; 94(2): 343-360.
- Mizumoto R et al. Effect of hepatic invasion on the choice of hepatic gallbladder: Histologic analysis of 32 surgical cases. World J Surg, 1998; 22: 262-267.
- 9. Morioka y et al. Modes of spread of gallbladder carcinoma: A study of autopsied cases. Tan to Sui (J Bill Paner), 1983; 4: 1227.
- A. D J Park,JS Heo,S.H Choi,I.W Han.Validation of AJCC 8th Edition Stage for Gallbladder Cancer. HPB: September, 2018; 20(2): S212. B. Yun Shin Chun, Timothy M Pawlik, Jean-Nicolas Vauthey.8th Edition of the AJCC Cancer Staging Manual: Pancreas and Hapatobiliary Cancers:Annals of Surgical Oncology, April 2018; 25(4): 845-847.
- 11. Cited from Surgery Essence by Pritesh Singh: 6th Edition, 176.
- Dixon E, Vollmer C, Sahajpal A, Cattral M, Grant D, Doig C, Hemming A, Taylor B, Langer B, Greing P, Gallinger S. An aggressive surgical approach leads to improved survival in patients with gallbladder cancer. Ann Surg., 2005; 241: 385-394.
- Pitt HA. Gallbladder cancer what is an aggressive approach? [Editorial] Ann Surg. 2005~241(3):395-6.
- 14. Shimizu S et al. Anatomical limit of extended cholecystectomy for gallbladder carcinoma involving the neck of the gallbladder. Int Surg., 1998; 83: 21-23.
- 15. Fahim RB, Mc Donald JR, Richards JC, Ferris DO. Carcinoma of the gallbladder; a study of its modes of spread, Ann Surg., 1962; 156: 114-124.
- Hatakeyama K et al. Mode of hepatic spread from gallbladder carcinoma: an immune histochemical analysis of 42 hepatectomized specimens. Am J Surg Pathol, 2010; 34: 65-74.
- Ohashi T et al. "Extended" radical cholecystectomy for gallbladder cancer: Long-term outcomes, indications and limitations. World J Gastroenterol. 2012 Sep 14; 18(34): 4736-4743.

- 18. Horiguchi A, Miyakawa S, Ishihara S, et al. Gallbaldder bed resection or hepatectomy of segments 4a and 5 for pT2 gallbladder carcinoma: analysis of Japanese registration cases by the study group for biliary surgery of the Japanese Society of Hepato-Biliary-Pancreatic Surgery. J Hepatobiliary Pancreat Sci., 2013; 20(5): 18-524.
- Hamano M et al. Hepatic resection in 485 R0 pT2 and pT3 cases of advanced carcinoma of the gallbladder: results of a Japanese Society of Biliary Surgery survey – a multicenter study. J Hepatobiliary Pancreat Surg, 2009; 16(2): 204-2015.
- 20. Kuroiwa T et al. Liver metastasis from gallbladder carcinoma: anatomic correlation with cholecystic venous drainage demonstrated by helical computed tomography during injection of contrast medium in the cholecystic artery. Cancer, 2001; 92(2): 340-348.
- Vigano L et al. Incidence of finding residual disease for incidental gallballder carcinoma : implications for re -resection. J Gastrointest Surg, 2007; 11: 1478-86.
- 22. Kapoor VK, Benjamin IS. Resectional surgery for gall bladder cancer. Br J Surg, 1998; 85: 145-146.
- 23. Pandey M, Vishwakarma RA, Khatri AK, Roy SK, Shukla VK. Bile, bacteria and gallbladder carcinogenesis. J Surg Oncol, 1995; 58: 282–3.
- 24. Pandey M, Khatri AK, Dubey SS, Gautam A, Shukla VK. Erythrocyte membrane fatty acids profi le in patients with carcinoma of the gallbladder. J Surg Oncol, 1995; 59: 1–4.
- 25. Singh H, Pandey M, Shukla VK. Salmonella carrier state, chronic bacterial infection and gallbladder carcinogenesis. Eur J Cancer Prev, 1996; 5: 144.
- Nath G, Singh H, Shukla VK. Chronic typhoid carriage and carcinoma of the gallbladder. Eur J Cancer Prev, 1997; 6: 557–9.
- 27. Singh H, Nath G, Pandey M, Shukla VK. Carcinoma of the gallbladder is it a sequel of typhoid? Dig Dis Sci, 2000; 45: 900–3.
- Shukla VK, Prakash A, Tripathi BD, Reddy DCS, Singh S. Biliary heavy metals in cholelithiasis and carcinoma of the gallbladder. BMJ, 1998; 31: 1288– 9.
- 29. Shukla VK, Aryya NC, Pitale A, Pandey M, Dixit VK, Reddy CD, Gautam A. Metallothionein expression in carcinoma of the gallbladder. Histopathology, 1998; 33: 154–7.
- Shukla VK, Rastogi AN, Adukia TK, Raizada RB, Reddy DCS, Singh S. Organochlorine pesticide in carcinoma of the gallbladder: a case control study. Eur J Cancer Prev, 2001; 10: 153–6.
- Pandey M, Shukla VK. Diet and gallbladder cancer: a case control study. Eur J Cancer Prev, 2002; 11: 365–8.
- Rai A, Mohapatra SC, Shukla HS. A review of association of dietary factors in gall bladder cancer. Indian J Cancer, 2004; 41: 147–51.
- 33. Shukla VK, Adukia TK, Singh SP, Mishra CP, Mishra RN. Micronutrients, antioxidants, and

carcinoma of the gallbladder. J Surg Oncol, 2003; 84: 31–5.

- 34. Pandey M, Shukla VK. Life style, parity, menstrual and reproductive factors and risk of gallbladder cancer. Eur J Cancer Prev, 2003; 12: 269–72.
- Pandey M, Sharma LB, Shukla VK. Cytochrome P-450 expression and lipid peroxidation in gallbladder cancer. J Surg Oncol, 2003; 82: 180–3.
- 36. Gupta SK, Singh SP, Shukla VK. Copper, zinc and Cu/Zn ratio in carcinoma of the gallbladder. J Surg Oncol, 2005; 91: 204–8.
- Shukla VK, Tiwari SC, Roy SK. Biliary bile acid in cholelithiasis and carcinoma of the gallbladder. Eur J Cancer Prev, 1993; 2: 155–60.
- Shukla VK, Shukla PK, Pandey M, Rao BR, Roy SK. Lipid peroxidation product in bile of patients with carcinoma of the gallbladder. A preliminary study. J Surg Oncol, 1994; 56: 258–62.
- Pandey M, Khatri AK, Dubey SS, Gautam A, Shukla VK. Erythrocyte membrane stearic to oleic acid ratio in carcinoma of the gallbladder: a preliminary study. Eur J Surg Oncol, 1998; 24: 43– 6.
- Pandey M, Shukla VK, Singh S, Roy SK, Rao BR. Billiary lipid peroxidation products in gallbladder cancer: increased peroxidation or biliary stasis? Eur J Cancer Prev, 2000; 9: 417–22.
- 41. Pandey M, Sharma LB, Singh S, Shukla VK. Erythrocyte membrane fatty acid profi le and saturation index in gallbladder carcinogenesis: a case-control study. World J Surg Oncol, 2003; 1: 5.
- 42. Shukla VK, Prakash A, Chauhan VS, Singh S, Puneet. Biliary nitrate and risk of carcinoma of the gallbladder. Eur J Cancer Prev, 2004; 13: 355–6.
- 43. Dutta U, Garg PK, Kumar R, Tandon RK. Typhoid carriers among patients with gallstones are at increased risk for carcinoma of the gallbladder. Am J Gastroenterol, 2000; 95: 784–7.
- 44. Misra S, Chaturvedi A, Goel MM, Mehrotra R, Sharma ID, Srivastava AN, et al. Overexpression of p53 protein in gallbladder carcinoma in North India. Eur J Surg Oncol, 2000; 26: 164–7.
- 45. Misra SP, Gulati P, Thorat VK, Vij JC, Anand BS. Pancreaticobiliary ductal union in biliary diseases: an endoscopic retrograde cholangiopancreaticographic study. Gastroenterology, 1989; 96: 907–12.
- Singh MK, Chetri K, Pandey UB, Mittal B, Kapoor VK, Choudhuri G. Mutational spectrum of K-ras oncogene in Indian patients with gall bladder cancer. J Gastroenterol Hepatol, 2004; 19: 916–21.
- Singh MK, Pandey UB, Ghoshal UC, Srivenu I, Kapoor VK, Choudhuri G, Mittal B. Apolipoprotein B-100 XbaI gene polymorphism in gall bladder cancer. Hum Genet, 2004; 114: 280–3.
- Ghosh M, Kawamoto T, Koike N, Fukao K, Yoshida S, Kapoor VK, et al. Cyclogenase expression in the gallbladder. Int J Mol Med, 2000; 6: 527–32.
- 49. Ghosh M, Kamma H, Kawamoto T, Koike N, Miwa M, Kapoor VK, et al. MUC 1 core protein as a

53

marker of gallbladder malignancy. Eur J Surg Oncol, 2005; 31: 891–6.

- Khuroo MS, Mahajan R, Zargar SA, Javid G, Sapru S. Prevalence of biliary tract disease in India: a sonographic study in adult population in Kashmir. Gut, 1989; 30: 201–5.
- Kapoor VK, McMichael AJ. Gall bladder cancer leave no stones unturned. Indian J Surg, 2002; 64: 29–30.
- 52. Ijare OB, Somashekar BS, Gowda GAN, Sharma A, Kapoor VK, Khetrapal CL. Quantifi cation of glycine and taurine conjugated bile acids in human bile using 1H NMR spectroscopy. Magn Reson Med, 2005; 53: 1441–6.
- Srivastava M, Jadegoud Y, Gowda GAN, Sharma A, Kapoor VK, Khetrapal CL. An accurate method for cholesterol analysis in bile. Anal Lett, 2005; 38: 2135–41.